

Acute Generalized Exanthematous Pustulosis Induced by Dextropropoxyphene and Confirmed by Patch Testing

Sir,

Acute generalized exanthematous pustulosis (AGEP) is a potentially severe disease caused by drug intake in about 80% of cases (1). Oral rechallenge is not ethical because it may provoke a generalized eruption, even at a low dose (2). Patch testing is an elegant alternative to prove the causative role of a suspected drug (3, 4) and it is particularly useful when there may be several causative drugs.

We describe the first case of AGEP secondary to dextropropoxyphene, an opioid analgesic with various trade names widely used alone or combined with paracetamol (known as Antalvic, Diantalvic and Propofan in France, Darvon and Wygesic in the USA, Capadex and Digesic in Australia, Cosalgescic in the UK, Liberen in Italy, Dolotard and Distalgescic in Sweden, etc).

CASE REPORT

A 43-year-old woman was admitted for a febrile eruption (39.2°C) of acute onset. Four days before the admission, the patient had been treated with spiramycin (Rovamycine), tenoxicam (Tilcotil) and the combination of dextropropoxyphene, paracetamol, chlorpheniramine, caffeine and carbaspirin calcium (Propofan) for parotiditis. Clinical examination showed generalized erythema, with numerous pustules on the trunk (Fig. 1). Histological examination of a cutaneous biopsy showed a subcorneal unilocular pustule with dermal oedema and infiltration of polymorphonuclear cells within the dermis. Routine blood tests showed mild hyperleukocytosis ($1.3 \times 10^{10}/L$) with predominant neutrophils (1.0×10^{10}), raised erythrocyte sedimentation rate (60 mm at first hour) and elevated C-reactive proteins (102 mg/l, normal <8 mg/l). There was no evidence of viral infection in the stools. The patient was treated with topical corticosteroids and the cutaneous lesions disappeared in 12 days.

The patient had experienced 2 similar episodes in the last 5 years. Each episode was preceded by intake of dextropropoxyphene combined with paracetamol (Diantalvic).

Patch testing was carried out 1 month later with dextropropoxyphene, paracetamol, spiramycin, aspirin and tenoxicam, all diluted at 5% and 20% in water and petrolatum, respectively. All tests with dextropropoxyphene were positive, and the others remained negative. Patch testing with dextropropoxyphene was negative in 10 controls. Histological examination of a positive patch test showed dermal oedema and intra-epidermal pustules.

DISCUSSION

This case fulfilled the diagnostic criteria of AGEP established by Roujeau et al. (1). This is the first reported case with dextropropoxyphene. The causal relationship with dextropropoxyphene was very likely because all 3 episodes occurred 3–4 days after the patient started treatment with dextropropoxyphene. However, the other drugs could be suspected, particularly paracetamol, which had also been ingested before each episode in combination with dextropropoxyphene. Moreover, paracetamol (1, 5) and spiramycin (1, 4) have previously been reported to be causes of AGEP.

Patch testing was a valuable tool in establishing the



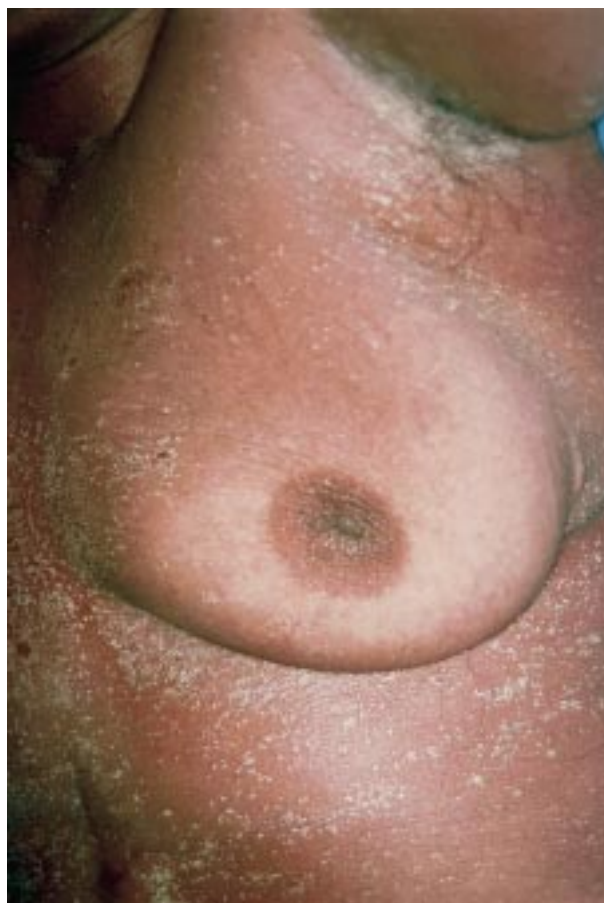

Fig. 1. Generalized erythema with numerous pustules on the trunk.

responsibility of dextropropoxyphene in this case, as in other cases of AGEP (3–5). Because they lack sensitivity (50%), negative tests do not allow a definitive conclusion (concentration or vehicle might have been inadequate) (4). However, a positive test result is of great value if controls remain negative, and it could be used at the same concentration and in the same vehicle for further patch testing with the same drug when it is suspected of being responsible for AGEP.

REFERENCES

1. Roujeau JC, Bioulac-Sage P, Bourseau C, Guillaume JC, Bernard P, Lock C, et al. Acute generalized exanthematous pustulosis: analysis of 63 cases. *Arch Dermatol* 1991; 127: 1333–1338.
2. Tsuda S, Kato K, Karashima T, Inou Y, Sasai Y. Toxic pustuloderma induced by ofloxacin. *Acta Derm Venereol* 1993; 73: 382–384.
3. Moreau A, Domp martin A, Castel B, Remond B, Leroy D. Drug-induced generalized exanthematous pustulosis with positive patch tests. *Int J Dermatol* 1995; 34: 263–266.
4. Wolkenstein P, Chosidow O, Fléchet ML, Robbiola O, Paul M, Dumé L, et al. Patch testing in severe cutaneous adverse drug

reactions including Stevens-Johnson syndrome and toxic epidermal necrolysis. *Contact Dermatitis* 1996; 35: 234–236.

5. Léger F, Machet L, Jan V, Machet MC, Lorette G, Vaillant L. Acute generalized exanthematous pustulosis associated with paracetamol. *Acta Derm Venereol* 2000; 78: 222–223.

Accepted March 13, 2000.

L. Machet¹, L. Martin¹, M. C. Machet², G. Lorette¹ and L. Vaillant¹
Departments of ¹Dermatology and ²Pathology, CHU Trousseau, F-37044 Tours Cedex 01, France.

The Effectiveness of Low-Dose Intravenous Immunoglobulin in Chronic Urticaria

Sir,

Recently, positive effects of high-dose intravenous immunoglobulin (IVIG) (2 g/kg body weight) have been observed in immune thrombocytopenic purpura (ITP) (1, 2) as well as in autoimmune blistering diseases (3). Furthermore, successful treatments of autoimmune chronic urticaria with high-dose IVIG was reported (4).

Herein, we describe a very beneficial effect in a patient with a long-standing chronic urticaria tested negatively in a skin test with autologous serum. Since positive effects in pemphigus foliaceus (5) had been observed recently using a reduced dosage of IVIG, a low-dose treatment seemed preferable in this patient.

A 63-year-old woman presented at our department with a 2-year history of chronic urticaria previously treated with antihistamines, dapsone, antibiotics and antimycotics in several departments of dermatology and allergology centres. At admittance, the patient was treated with a combination of H₁ and H₂ antihistamines. Despite this medication, 5 to 10 urticae, sized up to 10 cm in diameter, occurred 4 times/week indicating an urticaria score (4) of 8. We continued the antihistamine treatment and started an additional therapy with IVIG 0.2 g/kg body mass over 1 day with the re-administration of IVIG after 4 weeks. After the first application of IVIG, the urticaria score could be reduced to 1. At the time of re-administration, only a single lesion of about 1 cm in diameter was present. Finally, the urticaria score could be suppressed to 1 by repeated administrations of IVIG in intervals of 4 weeks. Therefore, IVIG at a low-dosage may also counteract in the familiar way with the immune system via Fc receptor blockade, anti-idiotypic antibodies and modulation of cytokines (6, 7).

In our opinion, this case clearly indicates that the

administration of IVIG might be effective in suppressing antihistamine resistant chronic urticaria. Furthermore, this effect can also be observed at the lower dose of 0.2 g/kg body mass, which has the considerable advantage of decreasing costs as well as a reduced risk of side effects.

REFERENCES

1. Blanchette V, Carcao M. Intravenous immunoglobulin G and anti-D as therapeutic interventions in immune thrombocytopenic purpura. *Transfus Sci* 1999; 19: 279–288.
2. Lazarus AH, Freedman J, Semple JW. Intravenous immunoglobulin and anti-D in idiopathic thrombocytopenic purpura (ITP): mechanisms of action. *Transfus Sci* 1999; 19: 289–294.
3. Harman KE, Black MM. High-dose intravenous immune globulin for the treatment of autoimmune blistering diseases: an evaluation of its use in 14 cases. *Br J Dermatol* 1999; 140: 865–874.
4. Donnell BF, Barr RM, Black AK, Francis DM, Kermani F, Niimi N et al. Intravenous immunoglobulin in autoimmune chronic urticaria. *Br J Dermatol* 1999; 138: 101–106.
5. Tóth GG, Jonkman MF. Successful treatment of recalcitrant penicillamine-induced pemphigus foliaceus by low-dose intravenous immunoglobulins. *Br J Dermatol* 1999; 141: 583–585.
6. Dwyer JM. Manipulating the immune system with immune globulin. *N Engl J Med* 1992; 326: 107–116.
7. Spellberg B. Mechanisms of intravenous immune globulin therapy. *N Engl J Med* 1999; 341: 57–58.

Accepted January 10, 2000.

Maximilian Kroiss, Thomas Vogt, Michael Landthaler and Wilhelm Stolz
Department of Dermatology, University of Regensburg, DE-93042, Regensburg.